

### **Unusual Stress ECG**

Samer Antonios, M.D.<sup>1</sup>
Prakash V. Raghavan, M.D.<sup>1,2</sup>
<sup>1</sup>University of Kansas
School of Medicine-Wichita
Department of Internal Medicine
<sup>2</sup>Raghavan Clinic, Wichita, KS

A 66-year-old white male was seen on follow-up with his cardiologist. He had a history of coronary artery disease and Percutaneous Transluminal Coronary Angioplasty with stent placement in the left anterior descending artery three years prior. His most recent echocardiogram showed a normal ventricular ejection fraction. He was hypertensive and had a history of hyperlipidemia. He also had a history of gastroesophageal reflux disease.

His ECG obtained at rest is shown below:

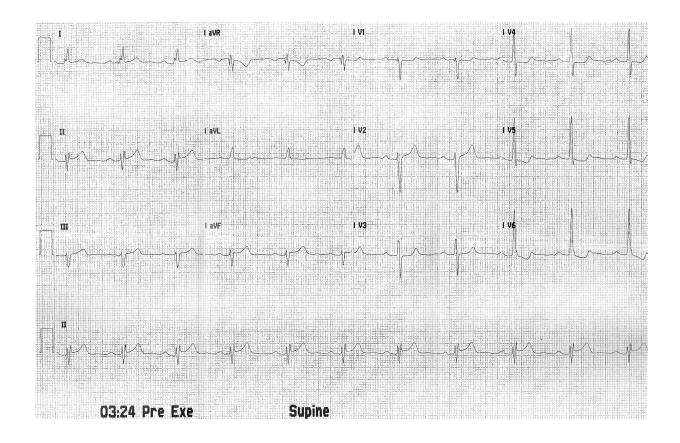

# His ECG after 3 minutes of exercise on the treadmill is below:

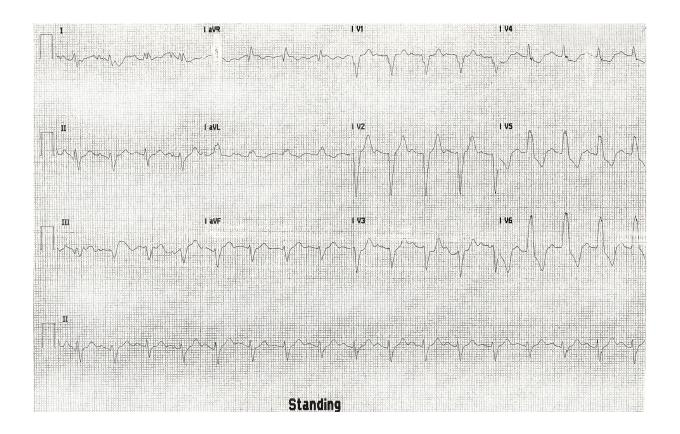

# What is the diagnosis?

- (A) Ventricular tachycardia
- (B) Multi-focal ventricular ectopy
- (C) Left bundle branch block
- (D) Conduction through an accessory pathway.

### **Correct Answer: C**

After the patient stopped the exercise, the left bundle branch block (LBBB) resolved and the QRS interval returned to baseline (see ECG after exercise below). Approximately 0.5% of all patients who undergo exercise testing develop a transient LBBB during exercise, but its prognostic significance is unclear. <sup>1-3</sup> Several published series of patients with this finding noted that exercise-induced LBBB occurs most commonly in the presence of underlying heart disease, particularly coronary artery disease (64% to 75%), but it has a variable incidence of cardiac events (36% to 50%). 3-5 Schneider and colleagues 1, based on their study with the Framingham population, noted that intermittent LBBB has the same mean age of onset and the same evolution and prognosis as those seen in subjects with fixed LBBB. A matched-control cohort study by Grady et al. showed that exercise-induced LBBB independently predicted a higher risk of death and major cardiac events (adjusted relative risk, 2.78). Exercise-induced LBBB does not always denote the presence of underlying coronary artery disease. It has been described in patients with normal coronary arteries and was associated with a better prognosis. The also has been described as a side effect of certain anti-arrhythmics and in the presence of other cardiac abnormalities, such as dilated cardiomyopathy, myocarditis and hypertrophic cardiomyopathy.<sup>8-13</sup> Although exercise-induced LBBB is rare, many new cases will be noted annually in the United States, where more than two million exercise stress tests are performed each year. <sup>14</sup> Therefore, exerciseinduced LBBB and its prognostic significance warrants attention among physicians who request stress testing for their patients.

#### The ECG after exercise is below:

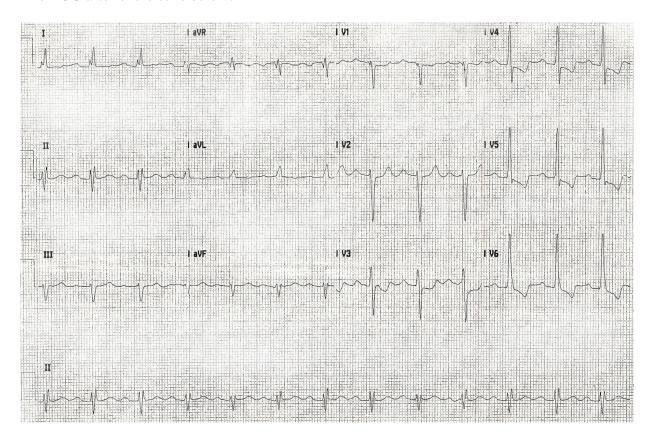

#### References

- <sup>1</sup> Schneider JF, Thomas HE Jr, Kreger BE, McNamara PM, Kannel WB. Newly acquired left bundle-branch block: the Framingham Study. Ann Intern Med 1979; 90:303-310.
- <sup>2</sup> Ellestad MH. Stress Testing: Principles and Practice. 2nd ed. Philadelphia, Pa: FA Davis Co Publishers, 1980:4.
- <sup>3</sup> Bounhoure J, Donzeau J, Doazan J, et al. Complete bundle branch block during exercise test. Clinical and coronary angiographic data. [French] Arch Mal Coeur Vaiss 1991; 84:167-171.
- <sup>4</sup> Wayne VS, Bishop RL, Cook L, Spodick DH. Exercise-induced bundle branch block. Am J Cardiol 1983; 52:283-286.
- <sup>5</sup> Williams MA, Esterbrooks DJ, Nair CK, Sailors MM, Sketch MH. Clinical significance of exercise-induced bundle branch block. Am J Cardiol 1988; 61:346-348.
- <sup>6</sup> Grady TA, Chiu AC, Snader CE, et al. Prognostic significance of exercise-induced left bundle-branch block. JAMA 1998; 279:153-156.
- <sup>7</sup> Candell Riera J, Oller Martínez G, Vega J, et al. Exercise-induced left bundle-branch block in patients with coronary artery disease versus patients with normal coronary arteries. [Spanish] Rev Esp Cardiol 2002; 55:474-480.
- <sup>8</sup> Panagides D, Bory M, Bonnet JL, et al. Flecainide exercise induced left bundle branch with chest pain. [French] Arch Mal Coeur Vaiss 1994; 87:111-114.
- Dilaveris P, Synetos A, Giannopoulos G, Massias S, Michaelides A, Stefanadis C. Exercise-induced left bundle branch block and propafenone administration. Int J Cardiol 2006; 106:279-281.
- <sup>10</sup>Aoki T, Motoyasu M, Simizu Y, et al. A case of dilated cardiomyopathy manifested by exercise-induced left bundle branch block. Jpn Circ J 1993; 57:573-577.
- <sup>11</sup>Benezet-Mazuecos J, Ibanez B, Farre J. Atypical left bundle branch block in dilative "burned-out" phase of hypertrophic cardiomyopathy. Pacing Clin Electrophysiol 2005; 28:1357-1359.
- <sup>12</sup>Aoki T, Nishikawa H, Motoyasu M, et al. Exercise-induced left bundle branch block in treadmill exercise test: Clinical significance and prognosis. [Japanese] Kokyu To Junkan 1992; 40:797-804.
- <sup>13</sup>De Martino G, Santamaria M, Parisi Q, Messano L, Crea F. Myocarditis as a cause of alternating left bundle branch block. J Interv Card Electrophysiol. 2004; 11:19-20.
- <sup>14</sup>Gibbons RJ, Balady GJ, Beasley JW, et al. ACC/AHA guidelines for exercise stress testing. A report of the American College of Cardiology/American Heart Association Task Force on Practice Guidelines (Committee on Exercise Testing). J Am Coll Cardiol 1997; 30:260-311.

Keywords: electrocardiography, bundle-branch block, coronary artery disease