

Introduction

Ossification of the posterior longitudinal ligament (OPLL) has been recognized as "Japanese Disease". However, OPLL has been well-documented in the United States affecting non-Asian patients as well.¹⁻⁴ The prevalence among the African-American population is very low.⁵ Magnetic resonance imaging noninvasively provides the most useful information about the degree and extent of spinal cord compression.⁶

Case Report

A 55-year-old African-American male was admitted to the hospital for left lower limb and right upper limb weakness. The patient had walking difficulty mainly due to the left foot drop. A CT scan of the brain showed an old one centimeter left periventricular left infarct. An MRI of the brain showed advanced demyelinating plaques scattered in his brain.

The patient was started on pulse steroids for suspicion of multiple sclerosis (MS) and was discharged after partial relief of his symptoms. He was re-admitted, after being lost to follow-up, four months later for the same weaknesses described above in addition to poor balance and staggering gait. Again, the patient was started on pulse steroids for MS based on the findings of the first MRI of the brain, while the report of the new MRI was pending. With minimal resolution of his symptoms on steroids and the new brain MRI report of no active MS,

Ossification of the Posterior Longitudinal Ligament Misdiagnosed as Multiple Sclerosis

Issam El Bizri, M.D.¹, Andrew D. Massey, M.D.¹, Teresa Reynolds M.D.^{1,2} ¹University of Kansas School of Medicine-Wichita Department of Internal Medicine ²Wichita Clinic, Wichita KS

an MRI of the cervical spine was obtained (Figure 1).

Neurosurgery confirmed the presence of OPLL along with complex osteophytes formation and probable congenital cervical narrowing. According canal to the clinical. and radiological neurological, findings, the patient had Grade IV myelopathy according to the Nurick Scale. The patient underwent an anterior cervical decompression. The patient's neurological symptoms were relieved dramatically in the 48 hours post-operation.

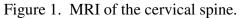

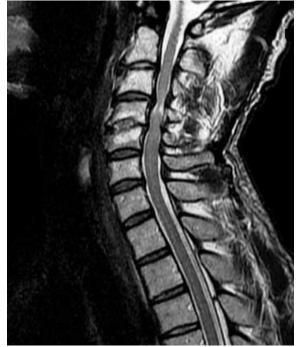

Discussion

Ossification of the cervical posterior longitudinal ligament (OPLL) represents a continuum of disease beginning with hypertrophy of the posterior longitudinal ligament (PLL) followed by progressive coalescence of centers of chondrification and ossification. Initial hypertrophy of the PLL due to fibroblastic hyperplasia is followed by increased collagen deposition progressive mineralization and and cartilaginous in-growths leading to ossification centers that eventually mature into Haversian canals.

A genetic locus for OPLL most likely is located close to the human leukocyte antigen (HLA) site on chromosome 6-p.^{4,7} Patients with diffuse idiopathic skeletal hyperostosis (DISH), half of whom have OPLL, test positive for that HLA antigen.⁸ An autosomal-dominant mode of OPLL inheritance frequently is inferred as one quarter of the siblings of OPLL patients manifesting the disease and demonstrating two concurrent strands of HLA.9-11 The pathophysiological similarity between DISH and OPLL and the fact that both are linked to HLA antigen make this antigen an area of intense investigation.

One quarter of North American and Japanese patients with cervical myelopathy exhibit OPLL.¹²⁻¹⁵ OPLL is found in C2–4 70% of the time, 15% in T1–4, and 15% in L1–3. Neural injury occurring in the presence of OPLL stems from direct mechanical or indirect ischemic compromise. Cervical OPLL also appears twice as often in males as in females.^{12,16-18}

OPLL in the African-American population has scarce data on its true incidence in that population.¹⁹ Even in DISH, the more diffuse variant, the demographics in the United States showed a much higher incidence in the white rather than the African-American or Native American population.²⁰ Two myelopathy grading scales are used: the Nurick Scale and the Japanese Orthopaedic Association (JOA) Scale. The Nurick Scale includes:

- Grade 0: intact, mild radiculopathy without myelopathy
- Grade I: mild myelopathy
- ➢ Grade II: mild-to moderate myelopathy
- ➢ Grade III: moderate myelopathy
- Grade IV: moderate to severe myelopathy
- Grade V: severe myelopathy, quadriplegia.^{13,14,16,21-23}

The JOA Scale catalogues the severity of myelopathy by using a 17-point scale.²⁴⁻²⁶

Direct anterior resection of OPLL results in improved postoperative outcomes. In the study by Fessler, et al.,²⁷ Nurick grades improved 86% of the time following anterior approaches. These surgical patients improved an average of 1.24 Nurick grades, whereas those undergoing laminectomy improved only 0.07 Nurick grades. Better clinical outcomes are encountered following anterior resection rather than posterior decompression of OPLL.^{12,14,19,28} This approach was adopted in our patient with satisfactory results.

References

- Epstein NE, Grande DA, Breitbart AS. In vitro characteristics of cultured posterior longitudinal ligament tissue. Spine 2002; 27:56-58.
- ² Ikegawa S, Kurokawa T, Hizuka N, Hoshino Y, Ohnishi I, Shizume K. Increase of serum growth hormonebinding protein in patients with ossification of the posterior longitudinal ligament of the spine. Spine 1993; 18:1757-1760.
- ³ Katoh S, Ikata T, Hirai N, Okada Y, Nakauchi K. Influence of minor trauma to the neck on the neurological outcome in patients with ossification of the posterior

longitudinal ligament (OPLL) of the cervical spine. Paraplegia 1995; 33:330-333.

- ⁴ Koga H, Sakou T, Taketomi E, et al. Genetic mapping of ossification of the posterior longitudinal ligament of the spine. Am J Hum Genet 1998; 62:1460-1467.
- ⁵ Inamasu J, Guiot BH, Sachs DC. Ossification of the posterior longitudinal ligament: An update on its biology, epidemiology, and natural history. Neurosurgery 2006; 58:1027-1039.
- ⁶ Hirai T, Korogi Y, Takahashi M, Shimomura O. Ossification of posterior longitudinal ligament and ligamentum flavum: Imaging features. Semin Musculoskelet Radiol 2001; 5:83-88.
- ⁷ Koga H, Hayashi K, Taketomi E, et al. Restriction fragment length polymorphism of genes of the alpha 2(XI) collagen, bone morphogenetic protein-2, alkaline phosphatase, and tumor necrosis factor-alpha among patients with ossification of posterior longitudinal ligament and controls from the Japanese population. Spine 1996; 21:469-473.
- ⁸ Resnick D, Guerra J Jr, Robinson CA, Vint VC. Association of diffuse idiopathic skeletal hyperostosis (DISH) and calcification and ossification of the posterior longitudinal ligament. AJR Am J Roentgenol 1978; 131:1049-1053.
- ⁹ Matsunaga S, Yamaguchi M, Hayashi K, Sakou T. Genetic analysis of ossification of the posterior longitudinal ligament. Spine 1999; 24:937-938.
- ¹⁰Sakou T, Taketomie E, Matsunaga S, Yamaguchi M, Sonoda S, Yashiki D. Genetic study of ossification of the posterior longitudinal ligament in the cervical spine with human leukocyte antigen haplotype. Spine 1991; 16:1249-1252.
- ¹¹Terayama K. Genetic studies on ossification of the posterior longitudinal

ligament of the spine. Spine 1989; 14:1184-1191.

- ¹²Epstein N. The surgical management of ossification of the posterior longitudinal ligament in 51 patients. J Spinal Disord 1993; 6:432-454.
- ¹³Epstein NE. Ossification of the posterior longitudinal ligament: Diagnosis and surgical management. Neurosurgery Quarterly 1992; 2:223-241.
- ¹⁴Epstein NE. The surgical management of ossification of the posterior longitudinal ligament in 43 North Americans. Spine 1994; 19:664-672.
- ¹⁵Takatsu T, Ishida Y, Suzuki K, Inoue H. Radiological study of cervical ossification of the posterior longitudinal ligament. J Spinal Disord 1999; 12:271-273.
- ¹⁶Epstein N. Diagnosis and surgical management of ossification of the posterior longitudinal ligament. Contemp Neurosurg 1992; 14:1-6.
- ¹⁷Epstein NE. Ossification of the posterior longitudinal ligament in evolution in 12 patients. Spine 1994; 19:673-681.
- ¹⁸Sodeyama T, Goto S, Mochizuki M, Takahashi J, Moriya H. Effect of decompression enlargement laminoplasty for posterior shifting of the spinal cord. Spine 1999; 24:1527-1531.
- ¹⁹Epstein N. Diagnosis and surgical management of cervical ossification of the posterior longitudinal ligament. Spine J 2002; 2:436-449.
- ²⁰Sarzi-Puttini P, Atzeni F. New developments in our understanding of DISH (diffuse idiopathic skeletal hyperostosis). Curr Opin Rheumatol 2004; 16:287-292.
- ²¹Epstein NE. Circumferential surgery for the management of cervical ossification of the posterior longitudinal ligament. J Spinal Disord 1998; 11:200-207.
- ²²Epstein NE: Complications following surgical procedures of ossification of the posterior longitudinal ligament in the cervical spine warranting additional

surgical correction. Neuro Orthoped 1998; 22:85-97.

- ²³Epstein NE. Evaluation and treatment of clinical instability associated with pseudoarthrosis after anterior cervical surgery for ossification of the posterior longitudinal ligament. Surg Neurol 1998; 49:246-252.
- ²⁴Okada K, Shirasaki N, Hayashi H, Oka S, Hosoya T. Treatment of cervical spondylotic myelopathy by enlargement of the spinal canal anteriorly, followed by arthrodesis. J Bone Joint Surg Am 1991; 73:352-364.
- ²⁵Yonenobu K, Hosono N, Iwasaki M, Asano M, Ono K. Laminoplasty versus subtotal corpectomy. A comparative study of results in multisegmental cervical spondylotic myelopathy. Spine 1992; 17: 1281-1284.

- ²⁶Yonenobu K, Hosono N, Iwasaki M, Asano M, Ono K. Neurologic complications of surgery for cervical compression myelopathy. Spine 1991; 16:1277-1282.
- ²⁷Fessler RG, Steck JC, Giovanini MA. Anterior cervical corpectomy for cervical spondylotic myelopathy. Neurosurgery 1998; 43:257-265.
- ²⁸Epstein NE. The value of anterior cervical plating in preventing vertebral fracture and graft extrusion after multilevel anterior cervical corpectomy with posterior wiring and fusion: Indications, results, and complications. J Spinal Disord 2000; 13:9-15.

Keywords: ossification of the posterior longitudinal ligament, multiple sclerosis, diagnosis, case report